# NON-OSSEOUS INTRADURAL TUBERCULOMA OF THE THORACIC SPINE WITH COMPRESSIVE MYELOPATHY

Shyam Duvuru<sup>1</sup>, Vivek Sanker<sup>2</sup>, Naureen Syed<sup>3</sup>, Prakash Gupta<sup>4</sup>, Sanjana Rajurkar<sup>5</sup>, and Tirth Dave<sup>6</sup>

<sup>1</sup>Apollo Speciality Hospitals Madurai
<sup>2</sup>Noorul Islam Institute of Medical Science and Research Foundation Medicity
<sup>3</sup>UTMDACC
<sup>4</sup>Virgen Milagrosa University Foundation
<sup>5</sup>Datta Meghe Institute of Higher Education & Research
<sup>6</sup>Bukovinian State Medical University

August 2, 2023

#### **INTRODUCTION:**

Tuberculosis remains a significant global health burden, with central nervous system (CNS) involvement being a rare but serious manifestation. While pulmonary tuberculosis is the most common form, extrapulmonary manifestations can affect various organs and systems. The CNS involvement in developing countries constitutes nearly 10% of all tuberculosis patients [1]. Tuberculomas with compressive myelopathies without bone involvement are an even rarer occurrence. In the differential diagnosis of extensive spinal cord injuries, particularly in young patients with a history of pulmonary tuberculosis or tuberculous meningitis, it is important to consider the possibility of an intradural extramedullary tuberculoma [2].

Here we will be discussing a case of intradural extramedullary tuberculosis of the thoracic spine, with progressive neurological dysfunction. Surgery aims to decompress the spinal cord and remove the tuberculoma, thereby relieving the pressure on the neural tissues and preventing further neurological deterioration [3-5]. The specific surgical technique employed depends on the location and extent of the tuberculoma.

Following surgery, anti-tubercular therapy is initiated to target the underlying tuberculosis infection. This typically involves a combination of multiple anti-tuberculosis medications, such as isoniazid, rifampicin, ethambutol, and pyrazinamide [2]. The duration of anti-tubercular therapy may vary but generally lasts several months to ensure complete eradication of the infection. Continual postoperative monitoring assumes paramount importance in assessing neurological recovery and treatment response. Concurrently, physiotherapy and rehabilitation assume significance in facilitating the functional restoration and enhancing the overall quality of life [1].

This report aims to discuss the diagnostic challenges, treatment strategy, and clinical outcomes, highlighting the importance of a multidisciplinary approach in managing this uncommon condition.

### CASE REPORT:

A 29-year-old man, who had been under treatment for disseminated tuberculosis for seven months, was admitted with progressive weakness of both lower limbs leading to difficulty in walking. There was no history of fever, cough, palpitations, or breathlessness. Physical examination revealed a palpable spleen but no lymphadenopathy. He had spastic paraparesis with involvement of right side more than the left. There was severe girdle pain at T5 level. The patient underwent a computed tomography (CT) chest, which

revealed multiple patchy resolving ground glass opacities and interlobular septal thickening in bilateral lower lobes, predominantly superior and posterior basal segments, suggesting resolving tuberculosis. Also, mild centrilobular emphysema in bilateral upper lobes with sub-centimeter right paratracheal and left paraaortic lymph nodes, the largest measuring 7 mm, were present. Other findings included splenomegaly measuring 17.6 cm and calcified hepatic granulomas (segment VII).

Magnetic Resonance Imaging (MRI) thoracic spine revealed a single 2.1 \*1.7 \* 1.45 cm intradural/juxta medullary and extramedullary mass appearing as well-defined T1-weighted low signal/ T2-weighted FLAIR bright signal with central necrosis and marginal enhancement after gadolinium (Gd) suggestive of immature tuberculoma at T5 level with surrounding edema (Figure 1: A, B, & C).

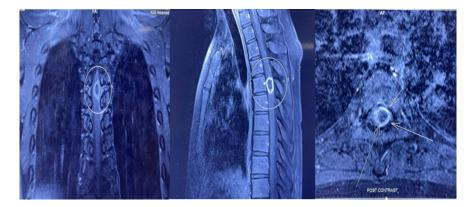

Figure 1: A, B, & C: The MRI images of the thoracic spine. A) Coronal T1-weighted MRI image shows a ring-like enhancing intradural lesion after gadolinium. B) Sagittal T1-weighted MRI image shows a 2.1 X1.7 X 1.45 cm intradural/juxta medullary and extramedullary mass with central necrosis and marginal enhancement after gadolinium suggestive of immature tuberculoma at T5 level. C) Axial T2-weighted image.

No evidence of vertebral TB, spinal tract infiltration, or engulfment was noted. A diagnosis of D5 Intradural extra medullary space-occupying lesion (SOL) with spastic paresis, cord compression, compressive myelopathy, disseminated tuberculosis, and post-tuberculous medication-induced hepatic granuloma was made. D4-D6 laminectomy and microsurgical excision under IONM was planned to remove the lesion. After pre-anesthetic assessment and consent, the patient underwent the procedure with the head held in a horseshoe, subperiosteal muscle dissection made, and laminae exposed. Durotomy was performed under a microscope and the lesion was visualized. A grayish-white, firm lesion with a central necrotic area was exposed (**Figure 2**).

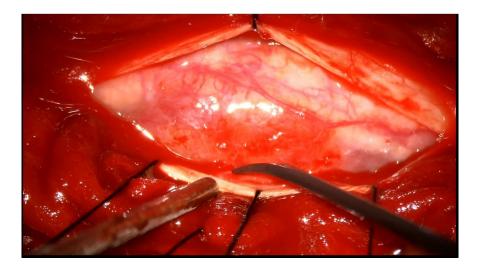

Figure 2. The capsule and necrotic component is seen which is densely adherent to spinal cord

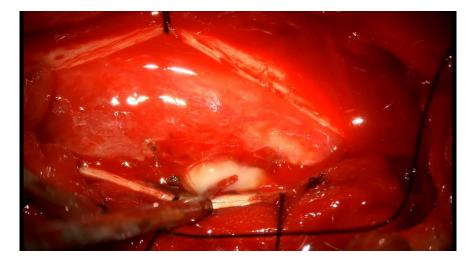

The pus was aspirated, followed by internal bulking using ultrasonic surgical aspirator (Figure 3, 4, 5). The thin rim of the capsule was left behind but was coagulated well. Homeostasis was achieved, and the dura was closed using a 5-0 proline continuous suture. The patient tolerated the procedure well. After surgery, he was treated with antibiotics, anti-diabetics, steroids, anti-tubercular drugs, anti-inflammatory, gastro protectives, antiemetics, and other supportive measures. Physiotherapy measures were instituted. The neurologist was involved in his paraparesis care, and an endocrinologist for glycemic control. He gradually improved symptomatically, able to walk with minimal support.

Figure 3. Intraoperative picture showing a densely adherent lesion with neovascularization

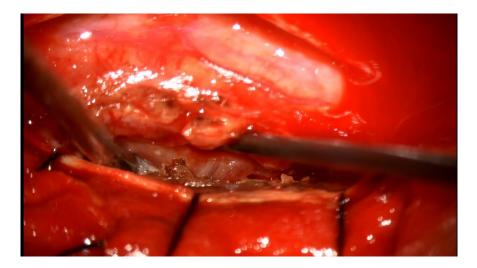

Figure 4. The capsule is incised and pus is delivered off the lesion

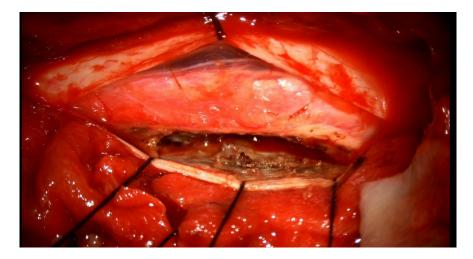

Figure 5. Post-excision status with decompression of the spinal cord

## DISCUSSION:

Tuberculosis (TB) remains a common health issue in developing countries even though TB has not been seen widely as before [6]. Osseous TB involvement may account for up to 35% of patients with extrapulmonary TB, and vertebral osteomyelitis infections (Pott's disease) account for 25–60% of all osseous infections caused by TB [7-9]. Approximately 10% of patients with extrapulmonary tuberculosis (TB) experience central nervous system (CNS) involvement, typically resulting from the bacteremic stage of the disease. During this stage, tuberculous lesions known as Rich foci may develop in the meninges or within the brain or spinal cord tissue [10,11]. After several months or even years, these foci can rupture into the cerebrospinal fluid, leading to meningitis, or they can enlarge and form tuberculomas within the brain or spinal cord parenchyma,

The *Mycobacterium* bacilli can also spread hematogenously to various parts of the body, including the brain, due to minor bacteremia. The pathogenesis of central nervous system tuberculosis involves the development of small foci of tuberculosis, known as Rich foci, in the brain, spinal cord or meninges [10]. Earlier studies by Rich and McCordock showed that TBM requires direct inoculation of the bacilli through a meningeal focus in the central nervous system. However, later studies showed that disseminated tuberculosis plays

a crucial role in the development of tuberculosis [12]. Tumor necrosis factor alpha (TNF- $\alpha$ ) is a critical cytokine in *M. tuberculosis* neuropathogenesis. Although it helps in granuloma formation and control of mycobacterial infections, local production of TNF- $\alpha$  in the central nervous system can alter the permeability of the blood-brain barrier and promote the progression of TBM [13].

*M. tuberculosis* has a unique ability to enter and multiply in macrophages. Human microglia are selectively infected by *M. tuberculosis* and the CD14 receptor facilitates engulfment of unopsonized bacilli by microglia. Microglia infected with *M. tuberculosis* produce a variety of cytokines and chemokines, including TNF- $\alpha$ , IL-6, IL-1 $\beta$ , CCL2, CCL5, and CXCL10. Microglia play a central role in the neuropathogenesis of tuberculosis, and their infection can lead to immunosuppressive effects, especially in more virulent strains [14].

Tuberculous meningitis is the most common form of central nervous system (CNS) tuberculosis (TB) compared to tuberculomas. Similarly, among various forms of spinal TB involvement such as Pott disease, non-osseous spinal TB, tuberculous spinal meningitis, and tuberculous arachnoiditis, non-osseous spinal tuberculoma is infrequent. In a review conducted by Dastur, 74 cases of spinal tuberculomas were analyzed, revealing that 65% were located extra-durally, 8% were intramedullary, 5% were intradural extramedullary, and 20% were arachnoidal [15-17]. Non-osseous spinal tuberculomas typically originate from a primary pulmonary focus, spreading hematogenously or through direct extension from hilar lymph nodes [18]. In our case, a rare and unexpected involvement occurred in the form of a non-osseous intradural extramedullary (IDEM) tuberculoma of the spinal cord, resulting in paraparesis despite the patient receiving antitubercular therapy (ATT). To our knowledge, this is the first reported case of a tuberculoma at the juxta-medullary location in the thoracic region.

The clinical presentation of the case aligns with the findings reported in the literature, which often show a higher prevalence among males [19]. The most common presentation in our case was spastic paraplegia, post-ATT liver failure, and respiratory problems associated with tuberculosis and COVID-19. Nevertheless, tuberculomas are slow growing with areas of necrosis that are encapsulated, avascular, and infrequently calcification. Our patient exhibited involvement of the thoracic spinal cord, which aligns with the reported incidence of up to 70% of cases in the literature. The thoracic spine is the most frequently affected site in Pott's syndrome [20]. The radiological imaging findings of tuberculomas can vary depending on the stage of the lesion. On MRI, tuberculomas may present with non-caseating granulomas or caseating granulomas characterized by a solid or liquid center [21]. The tuberculous lesion typically appears isointense on T1W images, isointense to hypointense on T2Wimages, and exhibits ring enhancement with a hypointense center on gadolinium-enhanced MR scans. As the lesion undergoes caseation, the center becomes bright and gives rise to a target sign, as observed in our case [22-24].

A combination of surgical intervention and medical treatment has shown excellent outcomes. While some authors argue that anti-tuberculous therapy alone is sufficient when a paradoxical reaction develops into a tuberculoma [25,26], a literature review on intradural extramedullary spinal tuberculoma confirms the limited effectiveness of medical therapy alone and highlights the need for surgical intervention [27-33]. The reason for the poor response to chemotherapy in this condition remains unclear. Therefore, we believe that surgery is warranted when intradural extramedullary spinal tuberculoma arises as a paradoxical response to therapy.

The list of similar published cases is mentioned in Table 1:

Case Report	Case age/Sex	Symptoms	Radiographic Findings	Treatment Plan	Outcome
-------------	--------------	----------	--------------------------	-------------------	---------

Kim et al, 2000 [34]	49/F	Seizure, facial palsy, left upper extremity weakness, paraparesis, hypesthesia below the T6 dermatome, urine incontinence	IDEM mass between the T1 and T2 spinal levels	Surgery and antitubercu- lous drugs	Paraparesis has improved, and urine function is normal
Muthukumar et al, 2006 [35]	14/F	Tonic-clonic seizure	Lesion in the spinal cord	T7-T12 Laminectomy	Power gradually increased during a three-month period
	45/F	Numbness, sphincter problems, and lower extremity inability	T1- weighted scans show tense le- sion spread- ing the cord, wherea weighted im- ages show hy- pointen- sity with a cen- tral re-	as T2-	The patient's neurological condition had not improved
Hristea et al, 2008 [36]	20/M	Lower-limb weakness and disorientation	gion of hyperintensi Obliterated thoracic and lumbar subarachnoid	ty. IV dexametha- sone and intrathecal methylprednisolone	when supported, walk
	40/M	Right-leg paresthesia, walking difficulties, and bladder incontinence	space Multiple intramedullary lesions at D4, D5—6, D8, D10, and D11	IV dexametha- sone and intrathecal methylprednisolone	The patient was able to walk without assistance, had modest sensory loss, moderate spasticity, and no sphincter problems
	29/M	Sensory loss, paresthesia, gradual lower limb weakness, and walking difficulties	At T8-9, a solitary intramedullary mass suggests tuberculoma	IV dexametha- sone and intrathecal methylprednisolone	The patient was able to walk on his

Ding et al, 2012 [37]	63/M	Weak hands and arms neck and thoracic discomfort	A shuttle-like mass with low signal intensity extending from C2 to C4 in the posterior epidural region, an intraspinal extradural mass, and a compressed and edematous spinal cord	C2-C4 laminectomy was used to decompress the spinal cord and remove the tumor	The patient recovered completely neurologically
Verma et al, 2013 [38]	68/M	Low back discomfort, left-sided lower- extremity weakness, and radiculopathy	A lobulated enhancing intrathecal mass at L1	Bilateral laminec- tomy and me- dial facetectomy	Reported minor discomfort, independent walking, and persistent weakness in just the left tibialis anterior muscle
Venkatesh et al, 2018 [39]	31/M	Mid-backache with growing weakening of both lower limbs, urgent micturition	T1 hypointense and T2 heterointense lesion seen posterior to the thoracic spinal cord, ranging from C7 to D5 vertebral levels	D1-D5 laminectomy	The patient showed normal bladder function and increased strength in both lower limbs (Grade 4-5)

 Table 1: List of case reports having similar presentation

## **CONCLUSIONS:**

Intradural extramedullary (IDEM) tuberculoma is a rare manifestation of central nervous system (CNS) tuberculosis, often arising as a result of paradoxical reactions to antitubercular medication. When patients on antitubercular therapy develop new-onset neurological deficits indicative of compressive myelopathy, IDEM tuberculoma should be considered as one of the potential causes. Early and accurate diagnosis, along with timely initiation of appropriate medical or surgical interventions, is crucial to prevent irreversible dysfunction. Excision plays a pivotal role in the treatment of this uncommon condition.

# CONFLICTS OF INTEREST:

None declared.

# AUTHOR CONTRIBUTION:

All the authors contributed equally in drafting, editing, revising and finalizing the case report.

# ETHICAL APPROVAL:

The ethical approval was not required for the case report as per the country's guidelines.

## CONSENT:

Written informed consent was obtained from the patient to publish this report.

#### DATA AVAILABILITY STATEMENT:

The data that support the findings of this article are available from the corresponding author upon reasonable request.

#### **REFERENCES:**

- Ma YZ, Cui X, Li HW, Chen X, Cai XJ, Bai YB. Outcomes of anterior and posterior instrumentation under different surgical procedures for treating thoracic and lumbar spinal tuberculosis in adults. *Int Orthop.* 2012;36(2):299-305. doi:10.1007/s00264-011-1390-8
- 2. Rajasekaran S, Khandelwal G. Drug therapy in spinal tuberculosis. *Eur Spine J.* 2013;22 Suppl 4(Suppl 4):587-593. doi:10.1007/s00586-012-2337-5
- 3. Polley P, Dunn R. Noncontiguous spinal tuberculosis: incidence and management. Eur Spine J. 2009;18(8):1096-1101. doi:10.1007/s00586-009-0966-0
- Dickinson FL, Finlay DB, Belton IP. Multifocal skeletal tuberculosis: bone scan appearances. Nucl Med Commun. 1996;17(11):957-962. doi:10.1097/00006231-199611000-00006
- 5. Hasegawa K, Murata H, Naitoh K, Nagano A. Spinal tuberculosis: report of an atypical presentation. *Clin Orthop Relat Res.* 2002;(403):100-103.
- Kayaoglu CR, Tuzun Y, Boga Z, Erdogan F, Gorguner M, Aydin IH. Intramedullary spinal tuberculoma: a case report. Spine (Phila Pa 1976). 2000;25(17):2265-2268. doi:10.1097/00007632-200009010-00020
- Davies PD, Humphries MJ, Byfield SP, et al. Bone and joint tuberculosis. A survey of notifications in England and Wales. J Bone Joint Surg Br. 1984;66(3):326-330. doi:10.1302/0301-620X.66B3.6427232
- Harada Y, Tokuda O, Matsunaga N. Magnetic resonance imaging characteristics of tuberculous spondylitis vs. pyogenic spondylitis. *Clin Imaging*. 2008;32(4):303-309. doi:10.1016/j.clinimag.2007.03.015
- 9. Tali ET. Spinal infections. Eur J Radiol. 2004;50(2):120-133. doi:10.1016/j.ejrad.2003.10.022
- Wood, M., & Anderson, M. (1998). Chronic meningitis. Neurological infections; major problems in Neurology.
- 11. Rich, A. R. (1933). The pathogenesis of tuberculous meningitis. Bull John Hopkins Hosp, 52, 5.
- HORNE NW. Tuberculous meningitis: problems in pathogenesis and treatment. Edinb Med J. 1951;58(9):413-429.
- Rock RB, Olin M, Baker CA, Molitor TW, Peterson PK. Central nervous system tuberculosis: pathogenesis and clinical aspects. Clin Microbiol Rev. 2008;21(2):243-261. doi:10.1128/CMR.00042-07
- Rieder HL, Snider DE Jr, Cauthen GM. Extrapulmonary tuberculosis in the United States. Am Rev Respir Dis. 1990;141(2):347-351. doi:10.1164/ajrccm/141.2.347
- 15. Dastur DK, Manghani DK, Udani PM. Pathology and pathogenetic mechanisms in neurotuberculosis. *Radiol Clin North Am.* 1995;33(4):733-752.
- Dastur HM. Diagnosis and neurosurgical treatment of tuberculous disease of the CNS. Neurosurg Rev. 1983;6(3):111-117. doi:10.1007/BF01742762
- Garg RK. Tuberculosis of the central nervous system. *Postgrad Med J.* 1999;75(881):133-140. doi:10.1136/pgmj.75.881.133
- Skendros P, Kamaria F, Kontopoulos V, Tsitouridis I, Sidiropoulos L. Intradural, eextramedullary tuberculoma of the spinal cord as a complication of tuberculous meningitis. *Infection.* 2003;31(2):115-117. doi:10.1007/s15010-002-3019-8
- 19. Ratliff JK, Connolly ES. Intramedullary tuberculoma of the spinal cord. Case report and review of the literature. J Neurosurg. 1999;90(1 Suppl):125-128. doi:10.3171/spi.1999.90.1.0125

- MacDonnell AH, Baird RW, Bronze MS. Intramedullary tuberculomas of the spinal cord: case report and review. *Rev Infect Dis.* 1990;12(3):432-439. doi:10.1093/clinids/12.3.432
- Jinkins JR, Gupta R, Chang KH, Rodriguez-Carbajal J. MR imaging of central nervous system tuberculosis. *Radiol Clin North Am.* 1995;33(4):771-786.
- Gupta RK, Gupta S, Kumar S, Kohli A, Misra UK, Gujral RB. MRI in intraspinal tuberculosis. Neuroradiology. 1994;36(1):39-43. doi:10.1007/BF00599194
- Chang KH, Han MH, Roh JK, et al. Gd-DTPA enhanced MR imaging in intracranial tuberculosis. *Neuroradiology*. 1990;32(1):19-25. doi:10.1007/BF00593936
- Compton JS, Dorsch NW. Intradural extramedullary tuberculoma of the cervical spine. Case report. J Neurosurg. 1984;60(1):200-203. doi:10.3171/jns.1984.60.1.0200
- Nicolls DJ, King M, Holland D, Bala J, del Rio C. Intracranial tuberculomas developing while on therapy for pulmonary tuberculosis. *Lancet Infect Dis.* 2005;5(12):795-801. doi:10.1016/S1473-3099(05)70299-1
- Afghani B, Lieberman JM. Paradoxical enlargement or development of intracranial tuberculomas during therapy: case report and review. *Clin Infect Dis.* 1994;19(6):1092-1099. doi:10.1093/clinids/19.6.1092
- Cruickshank GS, Johnston RA. Intradural, extramedullary spinal cord compression from tuberculous granuloma. Br J Neurosurg. 1996;10(1):93-95. doi:10.1080/02688699650040593
- Gökalp HZ, Ozkal E. Intradural tuberculomas of the spinal cord. Report of two cases. J Neurosurg. 1981;55(2):289-292. doi:10.3171/jns.1981.55.2.0289
- Mathuriya SN, Khosla VK, Banerjee AK. Intradural extramedullary tuberculous spinal granulomas. Clin Neurol Neurosurg. 1988;90(2):155-158. doi:10.1016/s0303-8467(88)80038-6
- 30. Natarajan M. Intraspinal granulomas. Neurol India. 1974;22(3):163-168.
- Parsons M, Pallis CA. Intradural spinal tuberculomas. *Neurology*. 1965;15(11):1018-1022. doi:10.1212/wnl.15.11.1018
- Roca B. Intradural extramedullary tuberculoma of the spinal cord: a review of reported cases. J Infect. 2005;50(5):425-431. doi:10.1016/j.jinf.2004.07.012
- Turgut M. Intradural tuberculous granuloma. Br J Neurosurg. 1997;11(3):264. doi:10.1080/02688699746393
- 34. Kim, M. S., Kim, K. J., Chung, C. K., & Kim, H. J. (2000). Intradural extramedullary tuberculoma of the spinal cord: a case report. *Journal of Korean medical science*, 15(3), 368–370. https://doi.org/10.3346/jkms.2000.15.3.368
- Muthukumar, N., Venkatesh, G., Senthilbabu, S., & Rajbaskar, R. (2006). Surgery for intramedullary tuberculoma of the spinal cord: report of 2 cases. *Surgical neurology*, 66(1), 69–74. https://doi.org/10.1016/j.surneu.2005.10.024
- 36. Hristea, A., Constantinescu, R. V., Exergian, F., Arama, V., Besleaga, M., & Tanasescu, R. (2008). Paraplegia due to non-osseous spinal tuberculosis: report of three cases and review of the literature. International journal of infectious diseases : IJID : official publication of the International Society for Infectious Diseases, 12(4), 425–429. https://doi.org/10.1016/j.ijid.2007.12.004
- 37. Ding, Q., Liu, Z., Sun, X., Ji, M. L., Wang, B., & Qiu, Y. (2012). Isolated extradural tuberculous granuloma of the cervical spine: a case report. European spine journal : official publication of the European Spine Society, the European Spinal Deformity Society, and the European Section of the Cervical Spine Research Society, 21 Suppl 4 (Suppl 4), S467–S470. https://doi.org/10.1007/s00586-011-2095-9
- Verma, K., Crothers, T., Neuman, B., Vaccaro, A., & Heller, J. (2013). Intradural Extramedullary Spinal Tuberculosis Diagnosed Eight Years After Treatment of the Primary Infection: A Case Report. JBJS case connector, 3(4 Suppl 2), e102. https://doi.org/10.2106/JBJS.CC.M.00080
- Venkatesh M, Suneetha P, Kumar VAK, Santhi V, Moscote-Salazar LR, Agrawal A. Intradural Extramedullary Tuberculoma Masquerading En Plaque Meningioma. Asian J Neurosurg. 2018 Jul-Sep;13(3):928-930. doi: 10.4103/ajns.AJNS\_116\_18.