Traversing boundaries inside the heart

Ines Oliveira¹, Isabel Cruz², Bruno Bragança¹, Rafaela Lopes¹, João Azevedo¹, and Aurora Andrade¹

July 10, 2022

Abstract

Paradoxical embolism is often a presumptive diagnosis as definitive evidence of venous thrombi, arterial embolism and a clot traversing a cardiac defect is extremely uncommon. We present a rare case report of a patient diagnosed with paradoxical embolism, in whom a thrombus-in-transit through a patent foramen ovale was identified.

Hosted file

Clinical Image - Clinical Case Reports.docx available at https://authorea.com/users/396865/articles/576416-traversing-boundaries-inside-the-heart

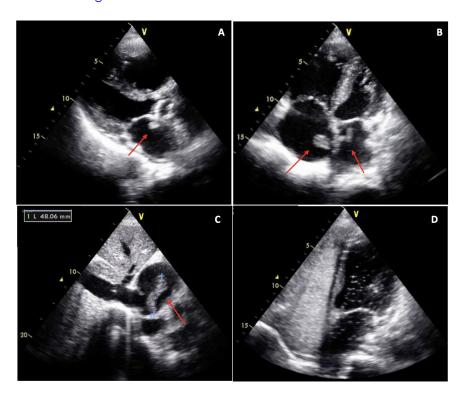

¹Centro Hospitalar Tamega e Sousa EPE

²Centro Hospitalar Tâmega e Sousa EPE