

REACTIVATION OF HERPES ZOSTER AFTER VACCINATION WITH AN INACTIVATED VACCINE: A CASE REPORT FROM NEPAL

SANGAM SHAH¹, Bikash Baral², Rajan Chamlagain³, Hritik Murarka⁴, Yagya Adhikari⁵, and Basanta Sharma Paudel³

¹Maharajgunj Medical Campus, Institute of Medicine

²Tribhuvan University Institute of Medicine

³Tribhuvan University Teaching Hospital

⁴Maharajgunj Medical Campus, Institute of Medicine, Tribhuvan University, Maharajgunj, 44600, Nepal

⁵Maharajgunj Medical Campus, Institute of Medicine, Tribhuvan University

September 26, 2021

Abstract

COVID-19 has been linked to a number of cutaneous symptoms in COVID-19 patients. Although herpes zoster (HZ) was the first sign of COVID-19 infection in several patients, cases of HZ after COVID-19 vaccination are rare. We report case of 51 years old male with Herpes Zoster after Sinopharm (Vero Cell).

Hosted file

Herpes.docx available at <https://authorea.com/users/429374/articles/539243-reactivation-of-herpes-zoster-after-vaccination-with-an-inactivated-vaccine-a-case-report-from-nepal>



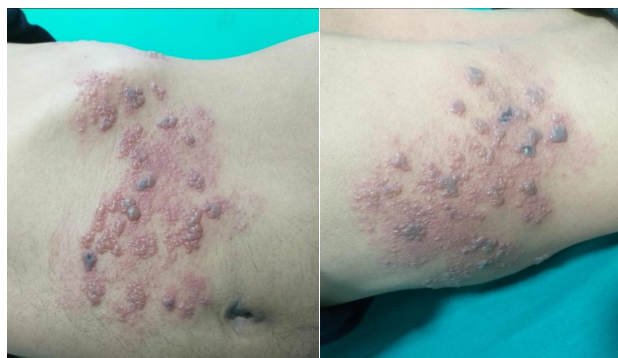

Figure 1: Herpes Zoster infection in patient after Sinopharm (Vero Cell) vaccine